

Fig. 1

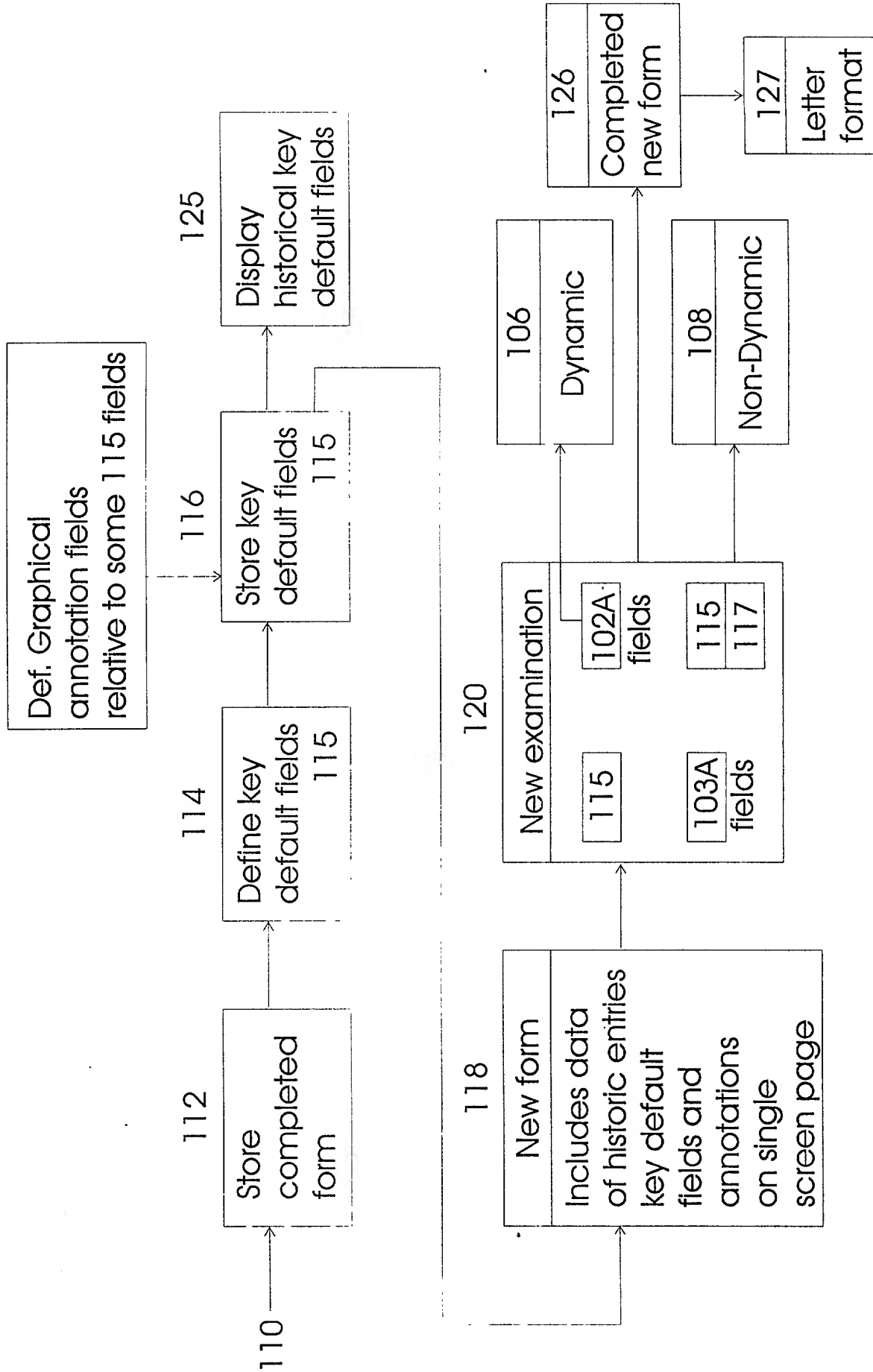

Fig. 2

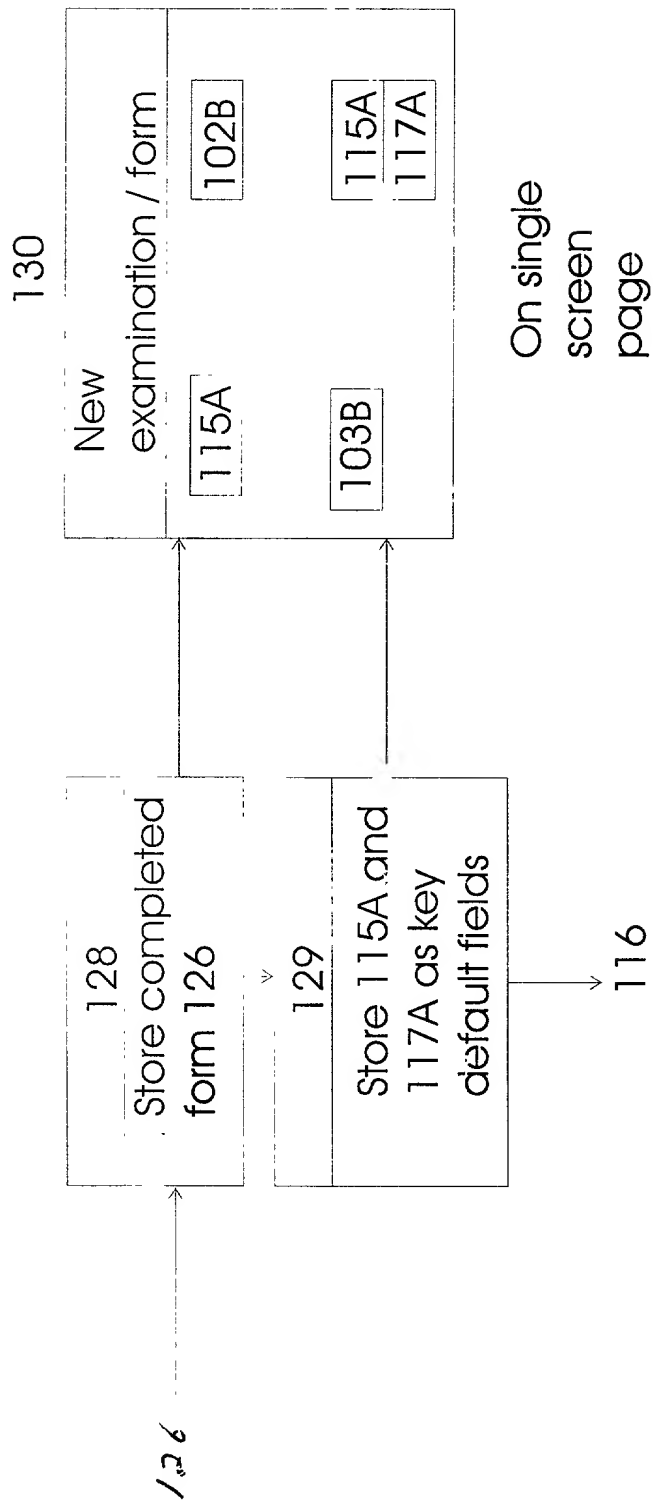

Fig. 3

|   |  |  |  |
|---|--|--|--|
| Smith, Bill<br>01/05/1956<br>01/04/1997   |  | Glasses rechecked: OD 2 day C/D blurred vision reading made worse after several min. |  |
| Aphlin Novacaine ASA<br>05                |  | Blurred vision: OS 3 months which is intermittent described as moderate              |  |
| OD 05 since 1981.                         |  | Blurred vision reading made worse after several min.                                 |  |
| No past history of any medical disease.   |  | Began 0.5% OS bid OS bid 4.<br>Iopidine 0.5% OS bid OS.                              |  |
| No significant history of disease.        |  | Oriented X 3, normal mood and affect.  |  |
| Normal ocular adnexa Normal ocular adnexa |  | The disc has normal physiologic cupping.   |  |
| Quiet without sign of inflammation.       |  | The posterior retina appears normal.   |  |
| Clear.                                    |  | The retinal vessels appear normal.   |  |
| Deep and clear.                           |  | Normal color and pigment pattern.  |  |
| Normal.                                   |  | Normal appearance without degeneration.  |  |
| Clear.                                    |  | Vitreous is clear.   |  |
| OD 11/05 33 JN OD 44/05 44 03 OD Cye      |  | 373.400 Biepharitis 362.30 Retinal Dystrophy   |  |
| OD 23/05 4 03 03 50PM 03 50PM             |  | 373.400 Biepharitis 362.30 Retinal Dystrophy   |  |

4-11

101

|  |  |  |  |
|--|--|--|--|
| <b>Sell, Lee</b>                           | Date: 01/03/1998                           | Time: 10:00 AM                             | Location: Ophthalmology                    |
| <b>Apirin Novacina ASA</b>                 | Date: 01/04/1997                           | Time: 10:00 AM                             | Location: Ophthalmology                    |
| <b>Cat OS since 1961.</b>                  |  |  |  |
| No past history of any medical disease.    |  |  |  |
| Patient does not relate any problems.      |  |  |  |
| No significant history of disease.         |  |  |  |
| <b>PERRLA</b>                              | <b>Full range of vision</b>                | <b>Full range of vision</b>                | <b>Full range of vision</b>                |
| <b>Normal ocular adnexa</b>                | <b>Normal ocular adnexa</b>                | <b>Normal ocular adnexa</b>                | <b>Normal ocular adnexa</b>                |
| <b>Quiet without sign of inflammation.</b> | <b>Quiet without sign of inflammation.</b> | <b>Quiet without sign of inflammation.</b> | <b>Quiet without sign of inflammation.</b> |
| <b>Clear.</b>                              | <b>Clear.</b>                              | <b>Clear.</b>                              | <b>Clear.</b>                              |
| <b>Deep and clear.</b>                     | <b>Deep and clear.</b>                     | <b>Deep and clear.</b>                     | <b>Deep and clear.</b>                     |
| <b>Normal.</b>                             | <b>Normal.</b>                             | <b>Normal.</b>                             | <b>Normal.</b>                             |
| <b>Clear.</b>                              | <b>Clear.</b>                              | <b>Clear.</b>                              | <b>Clear.</b>                              |
| <b>OD 11/05/98</b>                         | <b>OD 4/05/44</b>                          | <b>OD 07/22AM</b>                          | <b>OD 07/22AM</b>                          |

三、

DO

|  |  |              |  |
|--|--|--------------|--|
| <p>Snapped with Hise 1842-Dx<br/>hsp. Review independent 1.0pm</p> |  | <p>16</p>    |  |
| <p>102.1</p>   |  | <p>102.2</p> |  |
| <p>103.1</p>   |  | <p>103.2</p> |  |
| <p>107.1</p>   |  |              |  |
| <p>108.1</p>   |  |              |  |
| <p>109.1</p>   |  |              |  |
| <p>110.1</p>   |  |              |  |
| <p>111.1</p>   |  |              |  |
| <p>112.1</p>   |  |              |  |
| <p>113.1</p>   |  |              |  |
| <p>114.1</p>   |  |              |  |
| <p>115.1</p>   |  |              |  |
| <p>116.1</p>   |  |              |  |
| <p>117.1</p>   |  |              |  |
| <p>118.1</p>   |  |              |  |
| <p>119.1</p>   |  |              |  |
| <p>120.1</p>   |  |              |  |
| <p>121.1</p>   |  |              |  |
| <p>122.1</p>   |  |              |  |
| <p>123.1</p>   |  |              |  |
| <p>124.1</p>   |  |              |  |
| <p>125.1</p>   |  |              |  |
| <p>126.1</p>   |  |              |  |
| <p>127.1</p>   |  |              |  |
| <p>128.1</p>   |  |              |  |
| <p>129.1</p>   |  |              |  |
| <p>130.1</p>   |  |              |  |
| <p>131.1</p>   |  |              |  |
| <p>132.1</p>   |  |              |  |
| <p>133.1</p>   |  |              |  |
| <p>134.1</p>   |  |              |  |
| <p>135.1</p>   |  |              |  |
| <p>136.1</p>   |  |              |  |
| <p>137.1</p>   |  |              |  |
| <p>138.1</p>   |  |              |  |
| <p>139.1</p>   |  |              |  |
| <p>140.1</p>   |  |              |  |
| <p>141.1</p>   |  |              |  |
| <p>142.1</p>   |  |              |  |
| <p>143.1</p>   |  |              |  |
| <p>144.1</p>   |  |              |  |
| <p>145.1</p>   |  |              |  |
| <p>146.1</p>   |  |              |  |
| <p>147.1</p>   |  |              |  |
| <p>148.1</p>   |  |              |  |
| <p>149.1</p>   |  |              |  |
| <p>150.1</p>   |  |              |  |
| <p>151.1</p>   |  |              |  |
| <p>152.1</p>   |  |              |  |
| <p>153.1</p>   |  |              |  |
| <p>154.1</p>   |  |              |  |
| <p>155.1</p>   |  |              |  |
| <p>156.1</p>   |  |              |  |
| <p>157.1</p>   |  |              |  |
| <p>158.1</p>   |  |              |  |
| <p>159.1</p>   |  |              |  |
| <p>160.1</p>   |  |              |  |
| <p>161.1</p>   |  |              |  |
| <p>162.1</p>   |  |              |  |
| <p>163.1</p>   |  |              |  |
| <p>164.1</p>   |  |              |  |
| <p>165.1</p>   |  |              |  |
| <p>166.1</p>   |  |              |  |
| <p>167.1</p>   |  |              |  |
| <p>168.1</p>   |  |              |  |
| <p>169.1</p>   |  |              |  |
| <p>170.1</p>   |  |              |  |
| <p>171.1</p>   |  |              |  |
| <p>172.1</p>   |  |              |  |
| <p>173.1</p>   |  |              |  |
| <p>174.1</p>   |  |              |  |
| <p>175.1</p>   |  |              |  |
| <p>176.1</p>   |  |              |  |
| <p>177.1</p>   |  |              |  |
| <p>178.1</p>   |  |              |  |
| <p>179.1</p>   |  |              |  |
| <p>180.1</p>   |  |              |  |
| <p>181.1</p>   |  |              |  |
| <p>182.1</p>   |  |              |  |
| <p>183.1</p>   |  |              |  |
| <p>184.1</p>   |  |              |  |
| <p>185.1</p>   |  |              |  |
| <p>186.1</p>   |  |              |  |
| <p>187.1</p>   |  |              |  |
| <p>188.1</p>   |  |              |  |
| <p>189.1</p>   |  |              |  |
| <p>190.1</p>   |  |              |  |
| <p>191.1</p>   |  |              |  |
| <p>192.1</p>   |  |              |  |
| <p>193.1</p>   |  |              |  |
| <p>194.1</p>   |  |              |  |
| <p>195.1</p>   |  |              |  |
| <p>196.1</p>   |  |              |  |
| <p>197.1</p>   |  |              |  |
| <p>198.1</p>   |  |              |  |
| <p>199.1</p>   |  |              |  |
| <p>200.1</p>   |  |              |  |

FIG. 6

[illegible]

103.2



$$\frac{2}{3} \times 100 = 66\frac{2}{3}\%$$

| Patient Information  |     | Gas Perm |        | Blue    |        | Gold |        |
|--|-----|----------|--------|---------|--------|------|--------|
| Name   | Age | Test     | Result | Test    | Result | Test | Result |
| Sell, Lee  | 55  | 8.11 mm  | 136    | 7.62 mm |        |      |        |
| <p>Aspirin Novocaine ASA</p> <p>CA: OS since 1901.</p> <p>No past history of any medical disease.</p> <p>Patient does not relate any problems.</p> <p>No significant history of disease.</p> |     |          |        |         |        |      |        |
| <p>Normal ocular adnexa</p> <p>Normal ocul</p> <p>Quiet without signs of inflammation.</p> <p>Clear.</p> <p>Deep and clear.</p> <p>Normal.</p> <p>Clear.</p>                                 |     |          |        |         |        |      |        |
| <p>OD 11:05 PM</p> <p>OD 44:05 21</p> <p>OD 07:22 AM</p>   |     |          |        |         |        |      |        |

00  
-  
L

128



[illegible]